Evaluation of leak pressure and closure time of interrupted vs.

continuous double layer esophagotomy closure



Veterinary Research Scholars Program University of Missouri

Alex Schenk, F. A. (Tony) Mann, John Middleton, and Kim Aeschlimann

Small Animal
Soft Tissue Surgery
Veterinary Health Center

Veterinary Health Center
University of Missouri

Department of Veterinary Medicine and Surgery, College of Veterinary Medicine, University of Missouri, Columbia, Missouri

Background

- Foreign body retrieval is the most common indication for esophageal surgery in dogs¹
- Esophageal surgeries carry a higher incidence rate of complications than any other portion of the GI tract²
- Common complications: incisional dehiscence, stricture formation, regurgitation, and aspiration pneumonia¹⁻⁴
- Optimizing closure can improve mucosal apposition and reduce incisional tension thus reducing complications²⁻⁵
- There is currently no definite consensus on the proper method of esophagotomy closure
- Double layer closure patterns lead to better healing and higher postoperative leak pressure, but are technically challenging and slow relative to single layer patterns⁶
- A double layer simple continuous pattern has not been investigated

Hypothesis

- Double layer simple continuous closure will be faster to complete than double layer simple interrupted.
- Double layer simple continuous closure will achieve a similar leak pressure as double layer simple interrupted.

Methods

- Segments of intrathoracic esophagus were harvested from 28 healthy 8-9 week old swine.
- A cylindrical foreign body was passed through the lumen and positioned in the center of the segment.
- Each end of each segment was occluded and suspended with Rochester Pean forceps.
- Longitudinal 3-cm esophagotomy incisions were performed and the foreign body was removed.
- Two catheters were placed through the wall of the esophagus into the lumen; one connected to a fluid pump and the other to a pressure transducer.
- The incisions were closed according to their assigned group:
- Group 1: Double layer simple interrupted closure
- Group 2: Double layer simple continuous closure
- The time taken to close and postoperative leak pressure was recorded and compared between groups.

Simple interrupted takes more time to close

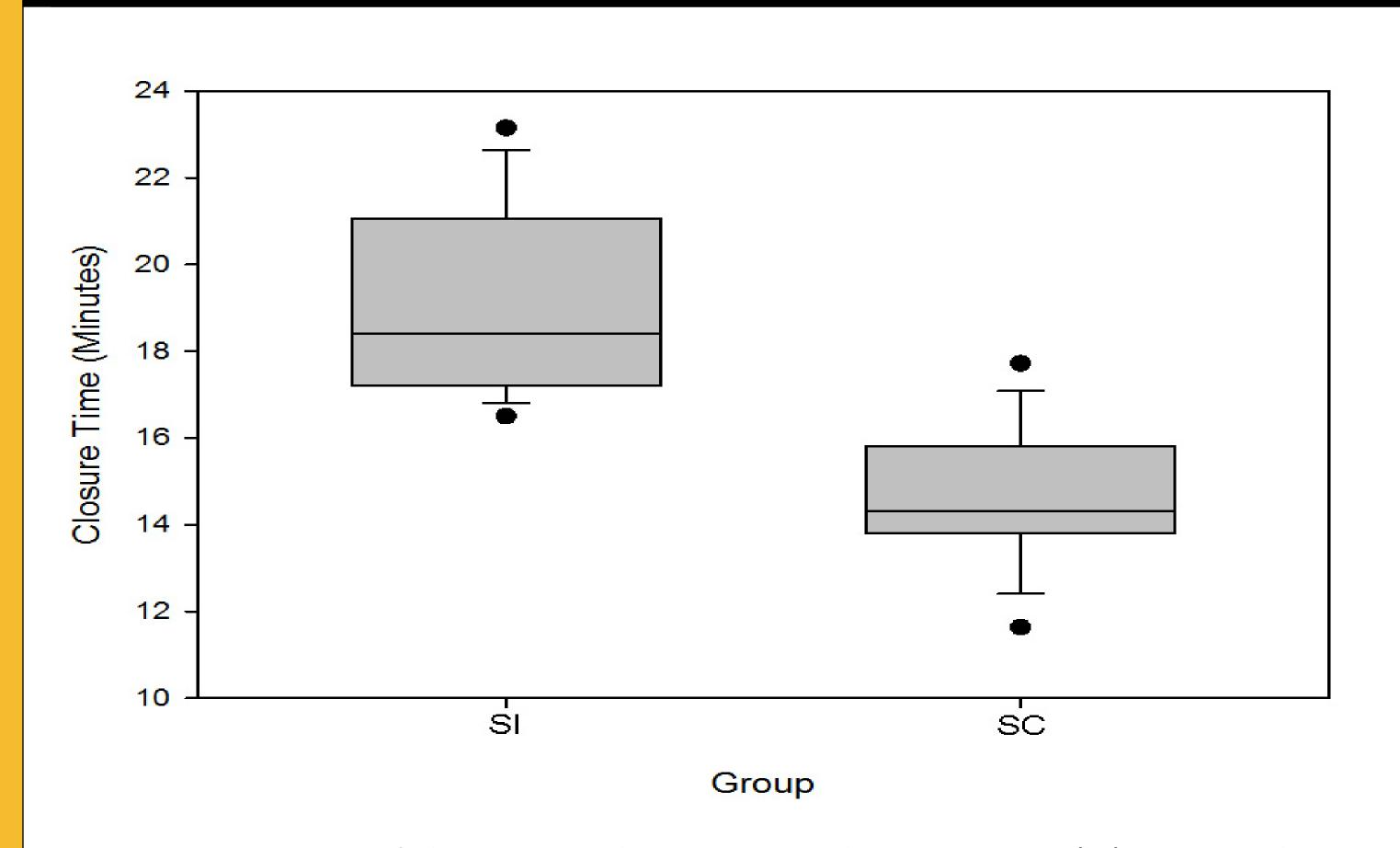

Figure 1:Comparison of closure time between simple interrupted (SI) and simple continuous (SC) closure patterns. Mean (\pm standard deviation) closure times were 19.2 min \pm 2.0 min for Group 1 (SI) and 14.7 min \pm 1.5 min for Group 2 (SC) (P < 0.01).

Simple interrupted achieves lower leak pressures

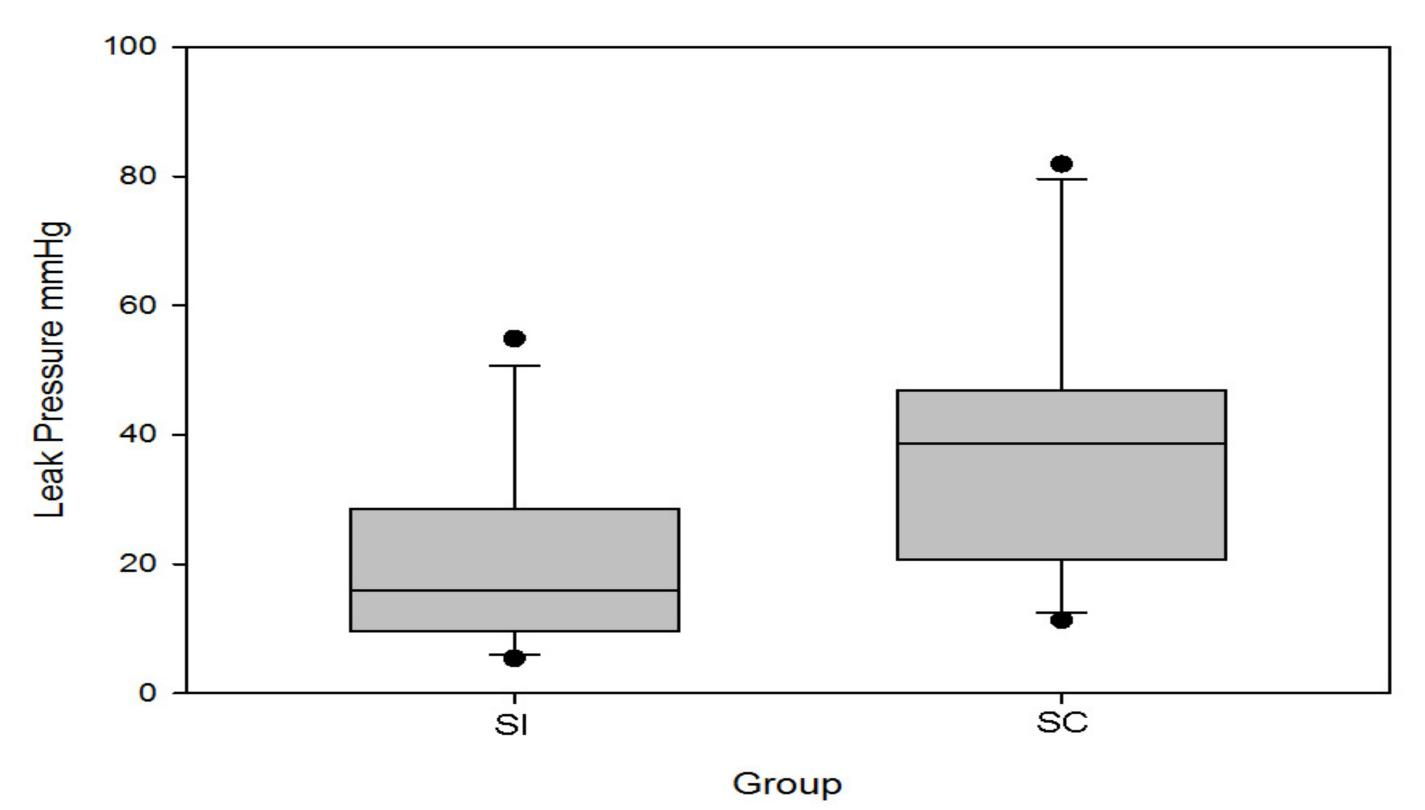

Figure 2: Comparison of postoperative leak pressure between simple interrupted (SI) and simple continuous (SC) closure patterns. Median (range) leak pressure was 16.0 mmHg (5.4-54.9 mmHg) for Group 1 (SI) and 38.7 mmHg (11.29-81.9 mmHg) for Group 2 (SC) (P = 0.03).

Conclusions

- The simple continuous pattern was significantly faster than the simple interrupted pattern while maintaining a better immediate seal as shown by the significantly higher median leak pressure
- The double layer simple continuous closure pattern may be superior to simple interrupted closure for repair of an esophageal incision or tear

Future Directions

- Further study in a live animal model is necessary to assess the effect of inflammation and the healing process across closure patterns
- Anatomic structural differences between species may warrant additional study using tissue from other species
- Assessment of closure patterns in other surgical procedures of the esophagus such as an esophageal resection
- Effect of the passage of a bolus on incision failure

Acknowledgements

- Funding and support provided by the Boehringer Ingelheim Veterinary Scholars Program and the University of Missouri Veterinary Research Scholars Program
- Special thanks to the Laughlin lab for providing laboratory space and equipment

References

- 1. Sutton JS, Culp WTN, Scotti K, et al. "Perioperative Morbidity and Outcome of Esophageal Surgery in Dogs and Cats: 72 Cases (1993-2013)" JAVMA. 249:7, 787-793 2016.
- 2. Fossum TW, Hedlund CS, Hulse DA, et al. "Surgery of the Esophagus". Small Animal Surgery, Second Edition, Chapter 21, 2002, pgs 307-337.
- 3. Flanders JA. Problems and complications associated with esophageal surgery. *Probl Vet Med* 1989; 1:183–194.
- 4. Tobias KM and Johnston SA. "Esophagus" *Veterinary Surgery: Small Animal*. 2012, Chapter 90, 1461-1483.
- Griffon D, Hamaide A. "Esophagoscopy and Esophageal Surgery".
 Complications in Small Animal Surgery. Chapter 43, pages 319-322. 2016
- 6. Oakes MG, et al. "Esophagotomy closure in the dog: a comparison of a double-layer appositional and two single-layer appositional techniques". *Vet Surg* 21:451, 1993.